

# Connective Tissue Grafts



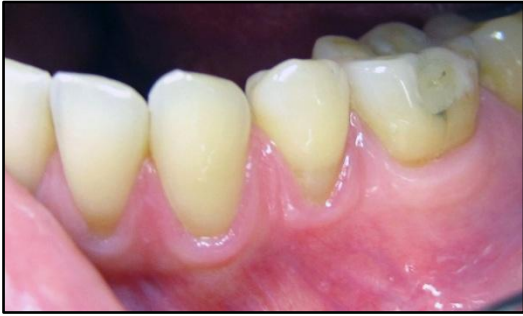

Tooth #35: 3mm recession,  
0.5mm AG



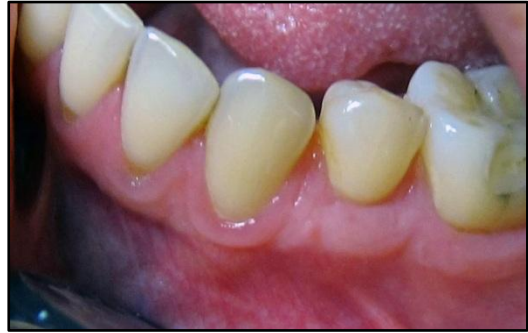

4 Months Post-CTG



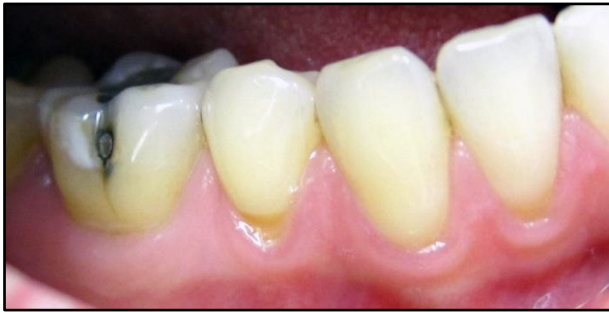

Tooth #45: 2mm recession



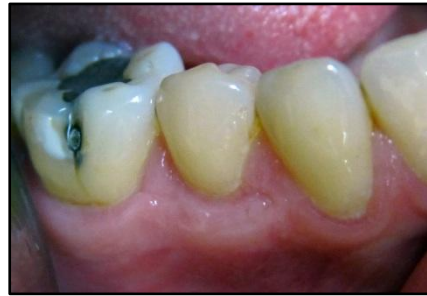

4 Months Post-CTG



# Free Gingival Graft



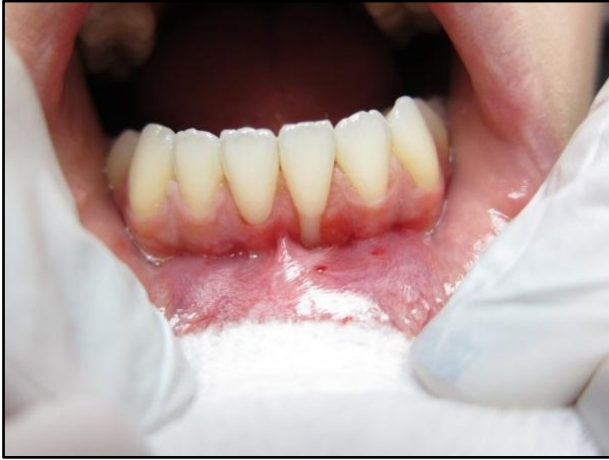

Recession & MAG #31



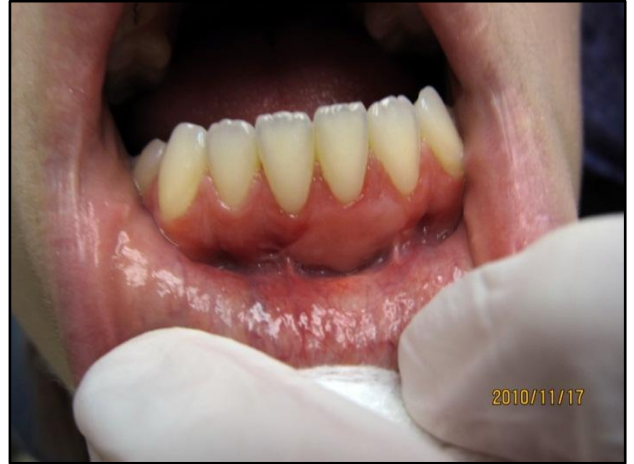

10 weeks post-FGG



# Ridge Augmentation & Implant Placement



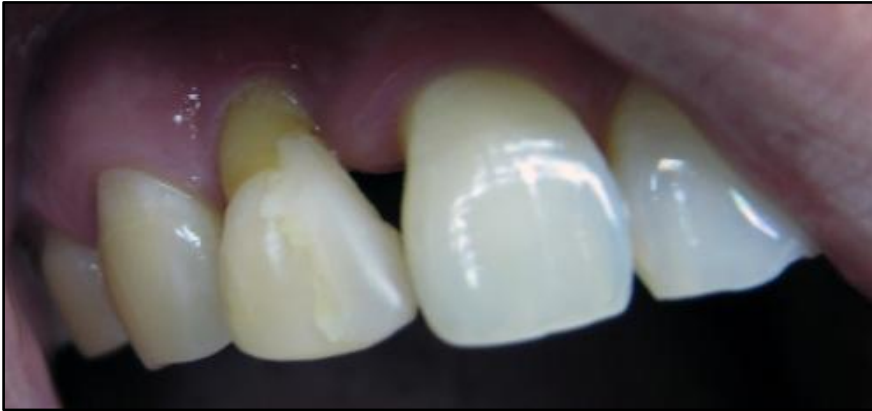

Pre-operative – Hopeless #12



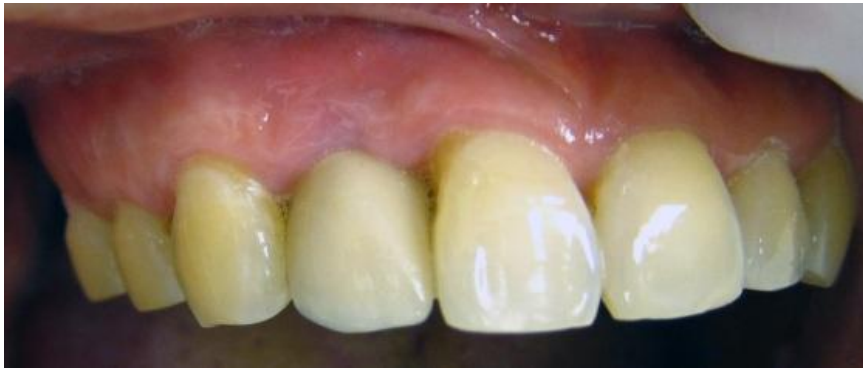

Final crown placement



# Buccal & Lingual Frenectomies



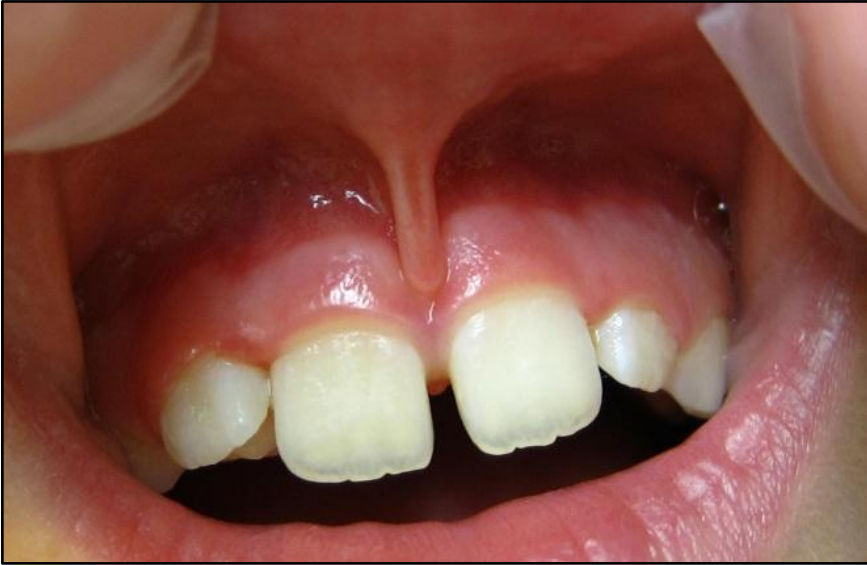

Buccal Pre-operative View



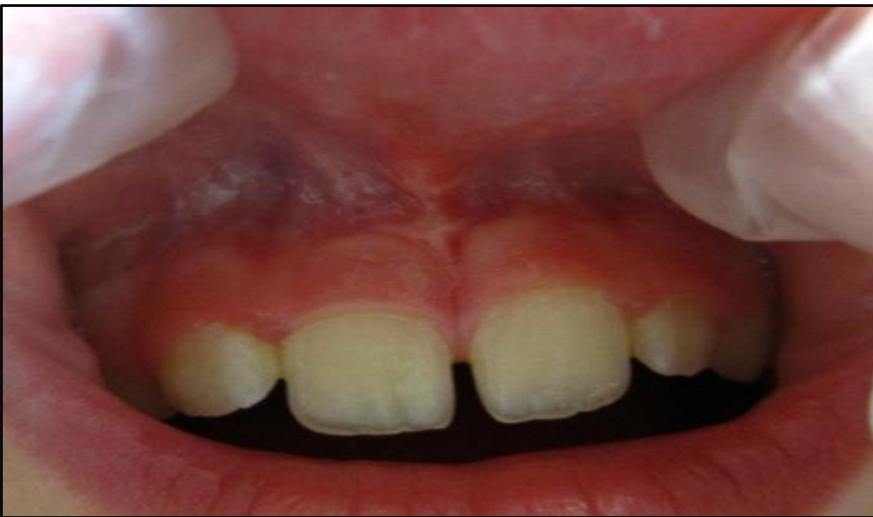

8 weeks Post-operative

